The site-specific distribution of atheromatous plaques in the coronary arteries

Jarosław Wasilewski, Monika Zofia Czaja-Ziółkowska, Mariusz Gąsior

3rd Department of Cardiology, School of Medical Sciences in Zabrze, Medical University of Silesia, Katowice, Poland

Adv Interv Cardiol 2023; 19, 3 (73): 195–201 DOI: https://doi.org/10.5114/aic.2023.131471

Abstract

The etiology of atherosclerosis is still unknown, but there are several hypotheses trying to explain this complex disease. Most consider atherosclerosis as a cholesterol storage disease. However, hypercholesterolemia is not a cause but a risk factor. Besides, like other well-known systemic risk factors, it does not explain the uneven distribution of atheromatous plaques in the vasculature. Atherosclerotic lesions develop mainly at vulnerable "risk points" of the arterial wall such as curvatures and near side branches, and predominantly in the left anterior descending (LAD), while the left circumflex (LCx) artery is relatively spared. Furthermore, atheromatous plaques are present mainly in the proximal segments in the LAD and LCx, in contrast to the right coronary artery (RCA), where plaques are more evenly distributed. The hemodynamic theory explains to some extent the distribution of atherosclerotic lesions and considers atherosclerosis as a reactive biological response of endothelial cells to wall shear stress. In this review, we discuss the interplay of concentration of low-density lipoproteins at the luminal surface and local hemodynamic forces (disturbed flow) that reduce wall shear stress in the process of plaque formation. Moreover, we present the distribution of atheromatous plaques in the coronary arteries in autopsy studies and imaging methods such as cardiac computed tomography angiography and invasive coronary angiography.

Key words: atherogenesis, atheromatous plaque distribution, low-density lipoprotein cholesterol, wall shear stress.

Introduction

The lipid hypothesis of atherogenesis regards atherosclerosis as a lipid storage disease that begins with subendothelial build-up of low-density lipoprotein cholesterol (LDL-C) [1]. Nevertheless, this is only a hypothesis, and the etiology of atherosclerosis has evolved over a span of time. To date, etiological research has identified numerous risk factors for atherosclerosis, and many believe that high cholesterol is one of the most important.

Literally, a causative factor cannot be a risk factor at the same time. This means no more and no less that hypercholesterolemia cannot be the cause, simply because it is already a well-known risk factor for atherosclerosis with a minor impact. In support of this assertion, for instance, no or a very weak association was found between LDL-C concentration and coronary calcification and the severity of coronary artery disease (CAD) imaging by cardiac computed tomography angiography (CCTA) [2–4]. In addition, LDL-C does not correlate with the degree of coronary atherosclerosis in invasive angiography and with peripheral atherosclerosis [5, 6]. There is even the concept of the cholesterol paradox [7]. For example, the analysis of serum lipids among 7,744 patients undergoing coronary artery calcium (CAC) or CCTA scanning revealed that LDL-C was inversely related to all-cause mortality [8].

Nevertheless, the lipid hypothesis of atherogenesis does not explain why hypercholesterolemia spares some arteries, such as the interior mammary arteries, while other sites within the vasculature commonly harbor lesions [9] (Figure 1). Therefore, the orthodox connotation of alterations in lipid metabolism with atherosclerosis requires verification.

In this review, we focus on the atherosclerotic lesion topography in the coronary arteries in autopsy studies and imaging modalities. In addition, alternative explanations for the non-random distribution of lesions based on hemodynamic disturbances and their effect on the vessel wall are discussed [10–13].

Corresponding author:

Monika Zofia Czaja-Ziółkowska MD, 3rd Department of Cardiology, School of Medical Sciences in Zabrze, Medical University of Silesia, Katowice, Poland, phone: +48 697027409, e-mail: Monikaa.Czaja@gmail.com **Received:** 11.05.2023, **accepted:** 19.06.2023.

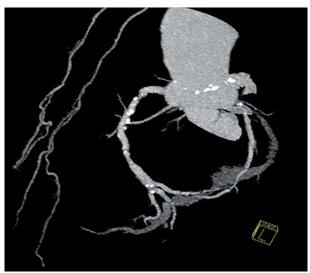

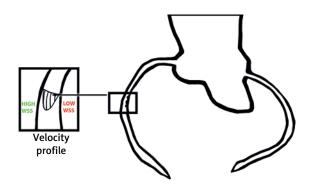

Figure 1. On the left side, angio view of the right and left coronary arteries. Despite advanced atheromatous lesions in the coronary arteries, both internal mammary arteries are free of atherosclerosis. On the right side, a schematic diagram of the velocity profile in the lumen of a curved coronary artery. Atheromatous lesions were more common on the myocardial side than on the opposite epicardial side of the arteries

Natural history of atherosclerosis and normal atheromatous plaque distribution in coronary arteries – autopsy studies

Atherosclerosis is a slow, progressive disease that may begin with the appearance of fatty streaks in the aorta [14]. Progression to fibrous plaques and more advanced lesions leads to symptomatic atherosclerosis [15]. Particularly susceptible sites are the aorta with its major branches, including lower extremity branches. An autopsy study of the coronary, carotid and superficial femoral arteries revealed that the initiation, speed of development, and phenotypic expression of atherosclerotic plaques are related to the anatomic localization of the arteries [16]. In addition, atherosclerotic lesions are not only site-specific, but occur predominantly on the outer walls of the bifurcation and on the inner curvatures [17].

The timing of atherosclerosis onset differs between individuals, but it has been proven that atherosclerosis begins in childhood as the deposition of cholesterol and its esters in the intima of large muscular arteries. The prevalence and extent of fatty streaks and fibrous plaques increase with age [18]. Moreover, it has been shown that the location and extent of coronary artery fatty streaks in young people correspond to the location and extent of raised lesions in the elderly [19, 20].

Several studies have shown that fatty streaks appear in the coronary arteries in the second decade of life [21]. However, Stary found that microscopic counterparts of fatty streaks are present in the left anterior descending (LAD) coronary artery in more than half of children 10–14 years of age [22]. The PDAY (Pathobiological Determinants of Atherosclerosis in Youth) research group revealed that approximately 1 in 20 men aged 25

to 29 years and 1 in 5 men aged 30 to 34 years had an advanced atherosclerotic lesion that caused stenosis of 40% or more in the proximal LAD artery from histological sections of LAD arteries from 760 victims of accidents, homicides, and suicides [23].

The particular LAD predisposition to plaque formation is confirmed by the comparison of post mortem computed tomography CAC study results with histologically observed calcification and the degree of luminal stenosis [24]. In addition, in the LAD and the left circumflex (LCx) artery lesions tend to gather in the proximal section, while in the right coronary artery (RCA) lesions have a more non-uniform distribution [25]. One study involving 102 hearts with CAD at autopsy demonstrated that proximal CAD was more common than distal CAD in both diabetic and nondiabetic patients [26]. Moreover, the most affected by spontaneous coronary dissection is the LAD, and vulnerable plaques leading to ST elevation myocardial infarction are found within the proximal third of the coronary arteries [27, 28].

The distribution of atherosclerotic plaques in CCTA

Calcification is the major feature of coronary atherosclerosis and occurs very early. However, it can only be detected when an increased amount is present, using either electron beam computed tomography or multidetector computed tomography. A positive calcium score emerges after the age of 40 in men and women [29]. Numerous CCTA studies have consistently reported the LAD susceptibility to atherosclerosis, less frequently the RCA, followed by the LCx and LM [30–35]. Similarly to post mortem examinations, CCTA studies also showed that proximal sections are atherosclerotic in the LAD and LCx, while the location of atherosclerotic plagues was more uniform in the RCA. Of the 30,154 participants in the SCAPIS (Swedish Cardiopulmonary Bioimage Study) cohort, in the early phase of atherosclerosis, defined as disease of only one coronary segment, the proximal LAD was most commonly involved [30]. In both patients with diabetes and renal diseases, the LAD was the most frequently involved vessel and the LM was the least affected [36, 37]. Using the CCTA methodology Bax et al. focusing on the extent and composition of atherosclerotic plaques among patients with varying risk of atherosclerotic CAD found that the atheromatous plaques in the LCx were decidedly less numerous and consisted of fewer non-calcified plaques, supporting prior evidence of a lower incidence of acute coronary events in this vessel [38].

A large prospective study evaluated 1,344 patients from an international registry after undergoing sequential CT scans with a mean interval of 3.3 years [32]. This study showed that plaque progression and the odds of an annual increase in plaque burden were less common with the LCx compared to the LAD and RCA. Researchers suggested that this is due to different stages of the disease process or different pathogenic milieu in the coronary arteries.

The EISNER (Early-Identification of Subclinical Atherosclerosis by Noninvasive Imaging Research) registry, focusing on patients with mild CAC, defined as a CAC score of 1-99, revealed that proximal CAC was associated with an increased incidence of major adverse cardiovascular events (MACE) [39]. Also, patients with proximal coronary involvement but without obstructive CAD had an increased risk of MACE in the multicenter CONFIRM (Coronary CT Angiography Evaluation for Clinical Outcomes: An International Multicenter) registry [40].

The distribution of atherosclerotic plaques in invasive coronary angiography

Based on the data from the National Registry of Procedures of Invasive Cardiology study of 3,208 young (below 40 years of age) patients in 2014 and 2017, it was found that the most common infarct-related artery was the LAD [41].

Three-vessel intravascular ultrasound (IVUS) imaging in 392 patients found that plaque ruptures occurred predominantly in the proximal section of the LAD, proximal and distal sections of the RCA, and throughout the LCx [42]. Another IVUS analysis showed a gradient of LAD plaque involvement from proximal to distal with sparse disease in the distal LAD. In contrast to the LAD, the proximal-to-distal plaque gradient in the RCA was less distinct [43]. Halon et al. studied the detailed distribution of coronary lesions in 302 patients with CAD who underwent coronary angiography for chest pain. In the LAD, atherosclerotic lesions were most common around the first diagonal branch [44]. In the LCx, the lesions were clustered around the origin of the first marginal branch. In the RCA, there was a predilection for narrowing between the infundibular and acute marginal branches and specifically around the origin of the right ventricular branch [44]. According to the Cardiovascular Medicine

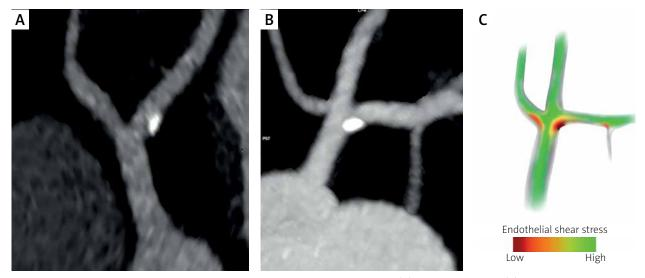

Figure 2. Curved MPR images of the left coronary artery bifurcation (**A**) and trifurcation (**B**). Calcified plaques are located on the lateral wall of the left anterior descending artery (**A**) and on the border of the lateral walls of the left main and left anterior descending artery (**B**). The anatomic features of the coronary division govern a complex local hemodynamic microenvironment (separation, recirculation, and secondary flow), leading to a local low and oscillatory wall shear stress, here located along the lateral walls of the vessel divisions. A schematic diagram of shear stress distribution in the left coronary artery trifurcation based on the principles of hemodynamics (**C**)

Database of Saitama Sekishinkai Hospital, of 3,268 patients with chronic kidney disease who underwent percutaneous coronary intervention, coronary lesions were observed in LAD in 56% of patients, compared to 28% and 22% in the RCA and LCx, respectively [45].

Is there a reason for the non-random distribution of atherosclerosis in the coronary arteries? What is the local risk factor?

As mentioned above, although the entire vascular bed is constantly exposed to systemic risk factors, including hypercholesterolemia, the formation of atherosclerotic lesions in the coronary arteries is not uniform. This claim is confirmed by the following observations. First, plaques develop predominantly in the LAD, while the LCx artery is relatively spared. Second, the plaques in the LAD and LCx are present mainly in the proximal segments, while in the RCA the plaques are more evenly distributed. Third, the variation in the occurrence of lesions is almost always eccentric and develops predominantly at lesion-prone "risk points" of the arterial vasculature, such as the lateral wall of the coronary branching, particularly when the angle between the daughter branches is wide [46], or in the proximity to side branches such as septal and diagonal branches (Figure 2).

Therefore, there must be a reason for this striking feature of the topography. Several theories have been proposed to explain the specific location of atherosclerotic plaques, including the discontinuation of the internal elastic lamina or perivascular adipose tissue dysfunction [47]. However, recent evidence supports the hypothesis that the distribution of plaque results from the interaction of local hemodynamic forces (disturbed flow) within the vessel wall [48, 49]. Hemodynamic theory considers atherosclerosis to be a reactive biological response of endothelial cells (ECs) to the imposition of frictional mechanical drag of blood flow on the artery wall, called wall shear stress (WSS) [50]. ECs exposed to a disturbed flow with low WSS at the "risk points" undergo reorganization. Shear-induced alterations in ECs' integrity and increased vascular permeability, with up-regulation of adhesion molecules, promote monocyte adhesion and migration into the subendothelial space. Further, elevated luminal LDL-C concentrations at low WSS locations contribute to LDL-C transport across the arterial intima [51–54]. Thus, both a low WSS and dyslipidemia promote an inflammatory response and plaque initiation and development.

As can be easily noted in the CCTA imaging technique, plaques develop along the inner curvature, where the blood flow is slower than along the outer wall. It is due to the non-axial blood flow inside the cross-section on the curved segments (the flow velocity in curved arteries is skewed to the outer wall, creating lower WSS on the inner curvature, where the chance of leukocytes' and

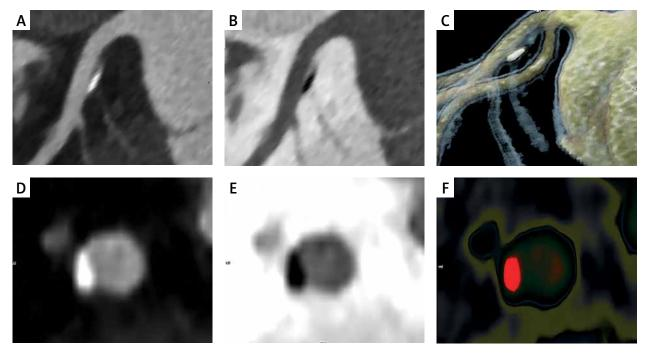

Figure 3. Curved MPR images of left anterior descending artery – LAD (A, B), cinematic rendering of LAD (C), curved MPR image of cross-sections through the plaque (D), inverted image (E), color scale (F). An eccentric, partly calcified plaque is located next to the first septal branch – the milking-like effect of the septal perforator [70]. Positive arterial wall remodeling and preserved arterial lumen diameter during early atherosclerosis (Glagov's remodeling) [56]

monocytes' adhesion and LDL migration to the intima is greater) (Figure 3). Thus, the plaques grow circumferentially from the inner toward the outer curvature of the artery arch [55–57]. Therefore, local flow disturbances dictate an eccentric plaque nature [58].

In vitro and in vivo experiments showed that ECs are critical sensors of shear stress that modulate endothelial structure, function, and permeability [59]. Low or low and oscillatory WSS triggers multiple pathways of intracellular signaling pathways that promote the expression of pro-proliferative and pro-inflammatory mechanosensitive genes while suppressing atheroprotective flow-dependent genes [60]. As a result, a flow-dependent inflammatory and infiltrative process is initiated with important implications for hemostasis and thrombosis, vascular tone, redox balance, vascular smooth cell proliferation and ultimately their osteoblastic transformation with subsequent plaque calcification [47]. This phenomenon of interplay of shear stress and ECs is called mechanotransduction and is a key mechanism linking blood flow to atherosclerosis [61–63]. Some authors postulate that local alterations in WSS may promote the transformation of stable plaque subtypes into unstable ones [64], and that a local low WSS provides incremental risk stratification of untreated coronary lesions in high-risk patients beyond the measures of plaque burden, low minimal lumen area and morphology [65].

These computational fluid dynamics technologies, which enable the quantification of hemodynamic forces acting on plaques in patient-specific geometric conditions, may improve the identification of culprit lesions for future acute coronary syndrome [66].

One of the vital questions regarding atherosclerosis is whether the internal mammary artery and the radial artery in their normal anatomical position are resistant to atherosclerosis. Another is why the internal mammary artery is more durable when used as a coronary graft, whilst the radial artery used as an aortocoronary graft is no longer protected. A thought-provoking explanation for the second question may be that the internal mammary artery used as a by-pass encounters flow conditions in its native environment, while the radial artery is anastomosed to the aorta [67]. Therefore, it is not without reason that atherosclerosis is regarded as a type of flow-dependent disease, mainly of the aorta and its branches. The key factor for such atherosclerosis distribution may be the behavior of pressure and flow pulses in the arteries as they travel away from the heart toward the periphery [68].

Conclusions

Mechanical forces associated with complex blood flow play an important role in atherosclerosis. Disturbed laminar flow or turbulent flow reduces WSS, which in turn causes modification of ECs' functions and structures with a subsequent flow-dependent ongoing inflammatory response. Increased vascular permeability and flow-dependent high luminal surface LDL-C concentration facilitate the LDL-C uptake in regions with low WSS [54, 69]. Shear-dependent upregulation of cellular adhesion molecules' expression promotes the trapping of monocytes in the subendothelial space, maintaining the inflammatory response. Therefore, hypercholesterolemia and low WSS play in one orchestra, and long-term exposure of ECs to reduced WSS promotes the buildup of atheromatous plaques.

In line with the above comments, the propensity to form plaques in the coronary arteries should be related to the geometry of the vascular architecture. The favored proximal LAD plaques' location should be attributed to the presence of side septal perforators and diagonal branches, which have a significant impact on the local flow field distribution and alter the local hemodynamic milieu [70]. The dispersion of atherosclerotic plaques in the LCx and RCA should also be ascribed to their branching pattern.

Acknowledgments

This work was supported by the National Science Centre (Poland) (grant number: UMO-2017/27/B/ST8/ 01046).

Conflict of interest

The authors declare no conflict of interest.

References

- Libby P, Hansson GK. From focal lipid storage to systemic inflammation: JACC Review Topic of the Week. J Am Coll Cardiol 2019; 74: 1594-607.
- Hecht HS, Superko HR. Electron beam tomography and National Cholesterol Education Program guidelines in asymptomatic women. J Am Coll Cardiol 2001; 37: 1506-11.
- Allison MA, Wright M, Tiefenbrun J. The predictive power of low-density lipoprotein cholesterol for coronary calcification. Int J Cardiol 2003; 90: 281-9.
- 4. Inoue H, Shiga Y, Tashiro K, et al. Association between the level of low-density lipoprotein cholesterol and coronary atherosclerosis in patients who have undergone coronary computed tomography angiography. Cardiol Res 2021; 12: 10-5.
- 5. Ravnskov U. Is atherosclerosis caused by high cholesterol? QJM 2002; 95: 397-403.
- Ravnskov U, de Lorgeril M, Diamond DM, et al. LDL-C does not cause cardiovascular disease: a comprehensive review of the current literature. Expert Rev Clin Pharmacol 2018; 11: 959-70.
- 7. Nilsson G, Leppert J, Ohrvik J. Enigma of the cholesterol paradox in acute myocardial infarction: lessons from an 8-year follow-up of all-cause mortality in an age-matched and sex-matched case-control study with controls from the patients' recruitment area. BMJ Open 2022; 12: e057562.
- Rozanski A, Han D, Blaha MJ, et al. Association between hypercholesterolemia and mortality risk among patients referred for cardiac imaging test: Evidence of a "cholesterol paradox?". Prog Cardiovasc Dis 2022; 74: 60-9.

- 9. Kraler S, Libby P, Evans PC, et al. Resilience of the internal mammary artery to atherogenesis: shifting from risk to resistance to address unmet needs. Arterioscler Thromb Vasc Biol 202; 41: 2237-51.
- 10. Malek AM, Alper SL, Izumo S. Hemodynamic shear stress and its role in atherosclerosis. JAMA 1999; 282: 2035-42.
- 11. Stone PH, Coskun AU, Kinlay S, et al. Effect of endothelial shear stress on the progression of coronary artery disease, vascular remodeling, and instent restenosis in humans: in vivo 6-month follow-up study. Circulation 2003; 108: 438-44.
- 12. Chatzizisis YS, Coskun AU, Jonas M, et al. Role of endothelial shear stress in the natural history of coronary atherosclerosis and vascular remodeling: molecular, cellular, and vascular behavior. J Am Coll Cardiol 2007; 49: 2379-93.
- 13. Mazzi V, De Nisco G, Hoogendoorn A, et al. Early atherosclerotic changes in coronary arteries are associated with endothelium shear stress contraction/expansion variability. Ann Biomed Eng 2021; 49: 2606-21.
- 14. Zieske AW, Malcom GT, Strong JP. Natural history and risk factors of atherosclerosis in children and youth: the PDAY study. Pediatr Pathol Mol Med 2002; 21: 213-37.
- 15. Strong JP, Malcom GT, Newman WP, et al. Early lesions of atherosclerosis in childhood and youth: natural history and risk factors. J Am Coll Nutr 1992; 11: 51S-4S.
- Dalager S, Paaske WP, Kristensen IB, et al. Artery-related differences in atherosclerosis expression: implications for atherogenesis and dynamics in intima-media thickness. Stroke 2007; 38: 2698-705.
- 17. Grøttum P, Svindland A, Walløe L. Localization of atherosclerotic lesions in the bifurcation of the main left coronary artery. Atherosclerosis 1983; 47: 55-62.
- Malcom GT, Oalmann MC, Strong JP. Risk factors for atherosclerosis in young subjects: the PDAY study. Pathobiological determinants of atherosclerosis in youth. Ann N Y Acad Sci 1997; 817: 179-88.
- 19. Montenegro MR, Eggen DA. Topography of atherosclerosis in the coronary arteries. Lab Invest 1968; 18: 586-93.
- 20. McGill HC Jr. Fatty streaks in the coronary arteries and aorta. Lab Invest 1968; 18: 560-4.
- 21. McGill HC Jr, McMahan CA, Herderick EE, et al. Effects of coronary heart disease risk factors on atherosclerosis of selected regions of the aorta and right coronary artery. PDAY Research Group. Pathobiological Determinants of Atherosclerosis in Youth. Arterioscler Thromb Vasc Biol 2000; 20: 836-45.
- 22. Stary HC. The sequence of cell and matrix changes in atherosclerotic lesions of coronary arteries in the first forty years of life. Eur Heart J 1990; 11 Suppl E: 3-19.
- McGill HC Jr, McMahan CA, Zieske AW, et al. Association of coronary heart disease risk factors with microscopic qualities of coronary atherosclerosis in youth. Circulation 2000; 102: 374-9.
- 24. Kaur M, Rahimi R, Razali F, et al. Association of coronary artery calcium score with calcification and degree of stenosis: an autopsy study. Malays J Pathol 2019; 41: 177-83.
- 25. Geske JB, Edwards WD, MacDonald RJ, et al. Location of coronary culprit lesions at autopsy in 41 nondiabetic patients with acute myocardial infarction. Am J Forensic Med Pathol 2010; 31: 213-7.
- 26. Hochman JS, Phillips WJ, Ruggieri D, et al. The distribution of atherosclerotic lesions in the coronary arterial tree: relation to cardiac risk factors. Am Heart J 1988; 116: 1217-22.

- 27. Wang JC, Normand SL, Mauri L, et al. Coronary artery spatial distribution of acute myocardial infarction occlusions. Circulation 2004; 110: 278-84.
- Nepal S, Bishop MA. Spontaneous Coronary Artery Dissection. In: StatPearls [Internet]. Treasure Island: StatPearls Publishing; 2023 Jan.
- 29. Mohan J, Bhatti K, Tawney A, et al. Coronary artery calcification. In: StatPearls [Internet]. Treasure Island (FL): StatPearls Publishing; 2022 Jan.
- 30. Bergström G, Persson M, Adiels M, et al. Prevalence of subclinical coronary artery atherosclerosis in the general population. Circulation 2021; 144: 916-29.
- Wasilewski J, Niedziela J, Osadnik T, et al. Predominant location of coronary artery atherosclerosis in the left anterior descending artery. The impact of septal perforators and the myocardial bridging effect. Kardiochir Torakochir Pol 2015; 12: 379-85.
- 32. Bax AM, Lin FY, van Rosendael AR, et al. Marked variation in atherosclerotic plaque progression between the major epicardial coronary arteries. Eur Heart J Cardiovasc Imaging 2022; 23: 1482-91.
- 33. Lee SE, Sung JM, Andreini D, et al. Differential association between the progression of coronary artery calcium score and coronary plaque volume progression according to statins: the Progression of AtheRosclerotic PlAque DetermIned by Computed TomoGraphic Angiography Imaging (PARADIGM) study. Eur Heart J Cardiovasc Imaging 2019; 20: 1307-14.
- 34. Enrico B, Suranyi P, Thilo C, et al. Coronary artery plaque formation at coronary CT angiography: morphological analysis and relationship to hemodynamics. Eur Radiol 2009; 19: 837-44.
- 35. Edwards FH, Peterson ED, Coombs LP, et al. Prediction of operative mortality after valve replacement surgery. J Am Coll Cardiol 2001; 37: 885-92.
- 36. Zhang J, Lv Z, Zhao D, et al. Coronary plaque characteristics assessed by 256-slice coronary CT angiography and association with high-sensitivity C-reactive protein in symptomatic patients with type 2 diabetes. J Diabetes Res 2016; 2016: 4365156.
- Deng W, Peng L, Yu J, et al. Characteristics of coronary artery atherosclerotic plaques in chronic kidney disease: evaluation with coronary CT angiography. Clin Radiol 2019; 74: 731.e1-9.
- Bax AM, Yoon YE, Gianni U, et al. Vessel-specific plaque features on coronary computed tomography angiography among patients of varying atherosclerotic cardiovascular disease risk. Eur Heart J Cardiovasc Imaging 2022; 23: 1171-9.
- 39. Tummala R, Han D, Friedman J, et al. Association between plaque localization in proximal coronary segments and MACE outcomes in patients with mild CAC: Results from the EISNER study. Am J Prev Cardiol 2022; 12: 100423.
- 40. Han D, Chen B, Gransar H, et al. Prognostic significance of plaque location in non-obstructive coronary artery disease: from the CONFIRM registry. Eur Heart J Cardiovasc Imaging 2022; 23: 1240-7.
- 41. Zasada W, Bobrowska B, Plens K, et al. Acute myocardial infarction in young patients. Kardiol Pol 2021; 79: 1093-8.
- 42. Hong MK, Mintz GS, Lee CW, et al. The site of plaque rupture in native coronary arteries: a three-vessel intravascular ultrasound analysis. J Am Coll Cardiol 2005; 46: 261-5.
- Golinvaux N, Maehara A, Mintz GS, et al. An intravascular ultrasound appraisal of atherosclerotic plaque distribution in diseased coronary arteries. Am Heart J 2012; 163: 624-31.
- 44. Halon DA, Sapoznikov D, Lewis BS, et al. Localization of lesions in the coronary circulation. Am J Cardiol 1983; 52: 921-6.

- 45. Czaja-Ziółkowska M, Głowacki J, Krysiński M, et al. Relationship between left main trifurcation angulation, calcium score, and the onset of plaque formation. Kardiol Pol 2023; 81: 48-53.
- 46. Ikeda N, Hayashi T, Gen S, et al. Coronary artery lesion distribution in patients with chronic kidney disease undergoing percutaneous coronary intervention. Ren Fail 2022; 44: 1098-103.
- Pescetelli I, Zimarino M, Ghirarduzzi A, et al. Localizing factors in atherosclerosis. J Cardiovasc Med (Hagerstown) 2015; 16: 824-30.
- Samady H, Molony DS, Coskun AU, et al. Risk stratification of coronary plaques using physiologic characteristics by CCTA: focus on shear stress. J Cardiovasc Comput Tomogr 2020; 14: 386-93.
- Malik J, Novakova L, Valerianova A, et al. Wall shear stress alteration: a local risk factor of atherosclerosis. Curr Atheroscler Rep 2022; 24: 143-51.
- Chatzizisis YS, Giannoglou GD, Parcharidis GE, et al. Is left coronary system more susceptible to atherosclerosis than right? A pathophysiological insight. Int J Cardiol 2007; 116: 7-13.
- Asakura T, Karino T. Flow patterns and spatial distribution of therosclerotic lesions in human coronary arteries. Circ Res 1990; 66: 1045-66.
- 52. Ku DN, Giddens DP, Zarins CK, et al. Pulsatile flow and atherosclerosis in the luman carotid bifurcation. Positive correlation between plaque location and low oscillating shear stress. Arteriosclerosis 1985; 5: 293-302.
- Weinberg PD. Haemodynamic wall shear stress, endothelial permeability and atherosclerosis-a triad of controversy. Front Bioeng Biotechnol 2022; 10: 836680.
- 54. Soulis JV, Fytanidis DK, Papaioannou VC, et al. Wall shear stress on LDL accumulation in human RCAs. Med Eng Phys 2010; 32: 867-77.
- Glagov S, Weisenberg E, Zarins CK, et al. Compensatory enlargement of human atherosclerotic coronary arteries. N Engl J Med 1987; 316: 1371-53.
- 56. Zinserling WD. Untersuchungen über Atherosklerose. 1. Über die Aortaverfettung bei Kindern. (Investigations of atherosclerosis. 1. Aortic fatty streaks in children.) Virchows Arch Pathol Anat Physiol Klin Med 1925; 255: 677-705.
- Holman RL, McGill HC Jr, Strong JP, et al. The natural history of atherosclerosis. The early aortic lesions as seen in New Orleans in the middle of the 20th century. Am J Pathol 1958; 34: 209-35.
- 58. van der Giessen AG, Wentzel JJ, Meijboom WB, et al. Plaque and shear stress distribution in human coronary bifurcations: a multislice computed tomography study. EuroIntervention 2009; 4: 654-61.
- 59. Qiu J, Zheng Y, Hu J, et al. Biomechanical regulation of vascular smooth muscle cell functions: from in vitro to in vivo understanding. J R Soc Interface 2013; 11: 20130852.
- Kong X, Chen S, Luo S, et al. Shear-induced ITGB4 promotes endothelial cell inflammation and atherosclerosis. Oxid Med Cell Longev 2022; 2022: 5842677.
- VanderLaan PA, Reardon CA, Getz GS. Site specificity of atherosclerosis: site-selective responses to atherosclerotic modulators. Arterioscler Thromb Vasc Biol 2004; 24: 12-22.
- 62. Zhou J, Li YS, Chien S. Shear stress-initiated signaling and its regulation of endothelial function. Arterioscler Thromb Vasc Biol 2014; 34: 2191-8.
- 63. He L, Zhang CL, Chen Q, et al. Endothelial shear stress signal transduction and atherogenesis: from mechanisms to therapeutics. Pharmacol Ther 2022; 235: 108152.

- 64. Brown AJ, Teng Z, Evans PC, et al. Role of biomechanical forces in the natural history of coronary atherosclerosis. Nat Rev Cardiol 2016; 13: 210-20.
- 65. Stone PH, Maehara A, Coskun AU, et al. Role of low endothelial shear stress and plaque characteristics in the prediction of nonculprit major adverse cardiac events: the PROSPECT study. JACC Cardiovasc Imaging 2018; 11: 462-71.
- 66. Lee JM, Choi G, Koo BK, et al. Identification of high-risk plaques destined to cause acute coronary syndrome using coronary computed tomographic angiography and computational fluid dynamics. JACC Cardiovasc Imaging 2019; 12: 1032-43.
- 67. Wasilewski J, Kiljański T (eds.). Biomechaniczna przyczyna miażdżycy. Wydawnictwo Politechniki Łódzkiej, Łódź 2011.
- Nichols WW, O'Rourke MF, McDonald DA. McDonald's blood flow in arteries: theoretical, experimental, and clinical principles. Hodder Arnol. Oxford University Press. London, New York 2005.
- 69. Chen X, Zhuang J, Huang H, et al. Fluid-structure interactions (FSI) based study of low-density lipoproteins (LDL) uptake in the left coronary artery. Sci Rep 2021; 11: 4803.
- Wasilewski J, Desperak P. Proximal LAD atherosclerosis: milking-like effect of the septal perforator branches. Jpn J Radiol 2015; 33: 523-4.